This lady presented as swelling and erythema over left eye.

Temperature 38°C, Glucose 22 mmol/l

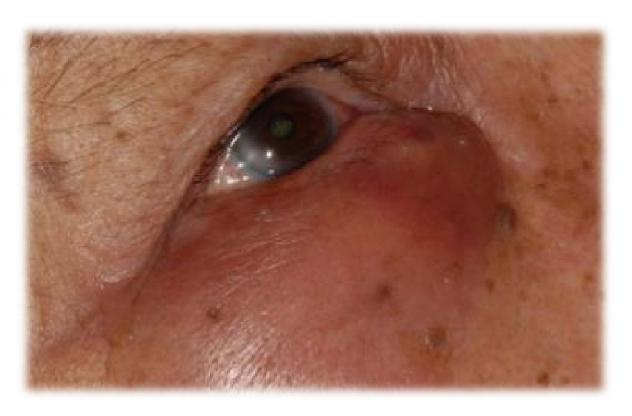

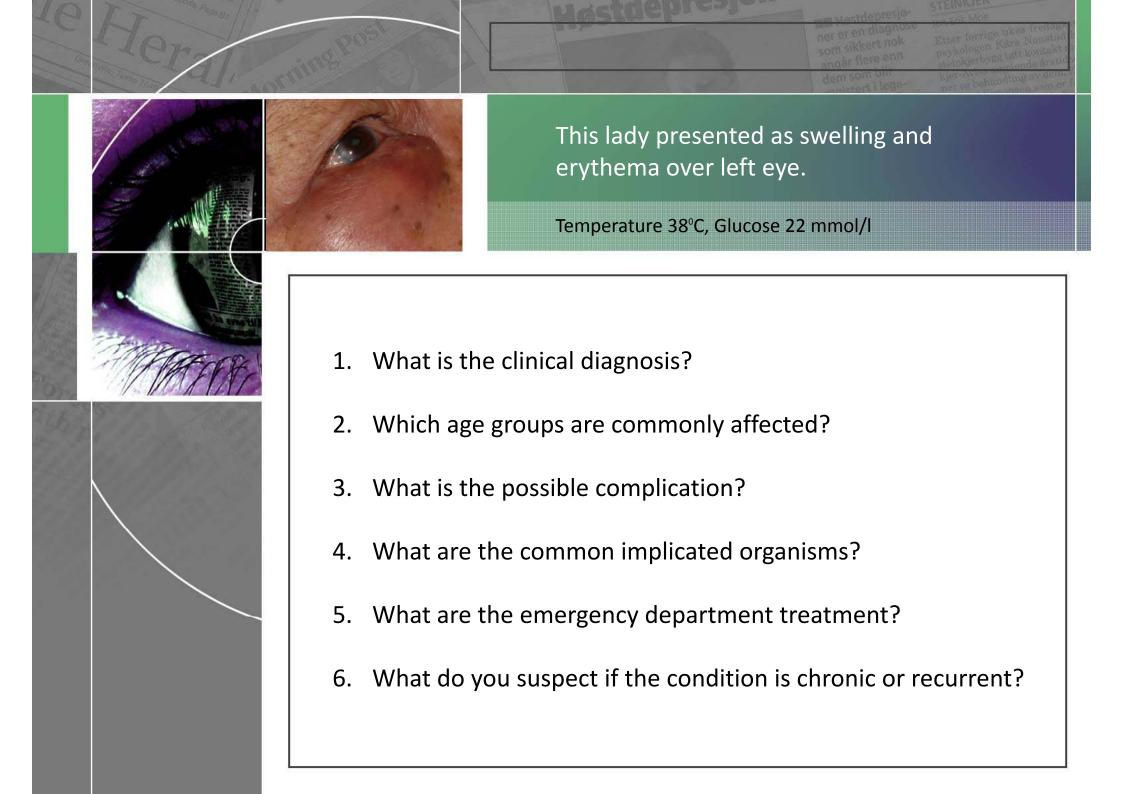

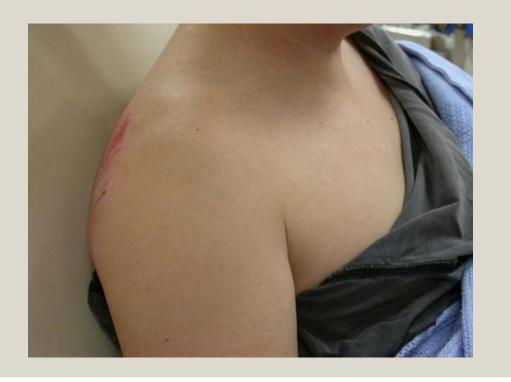

This gentleman fell from the bicycle and sustained right chest contusion during cycling down-slope



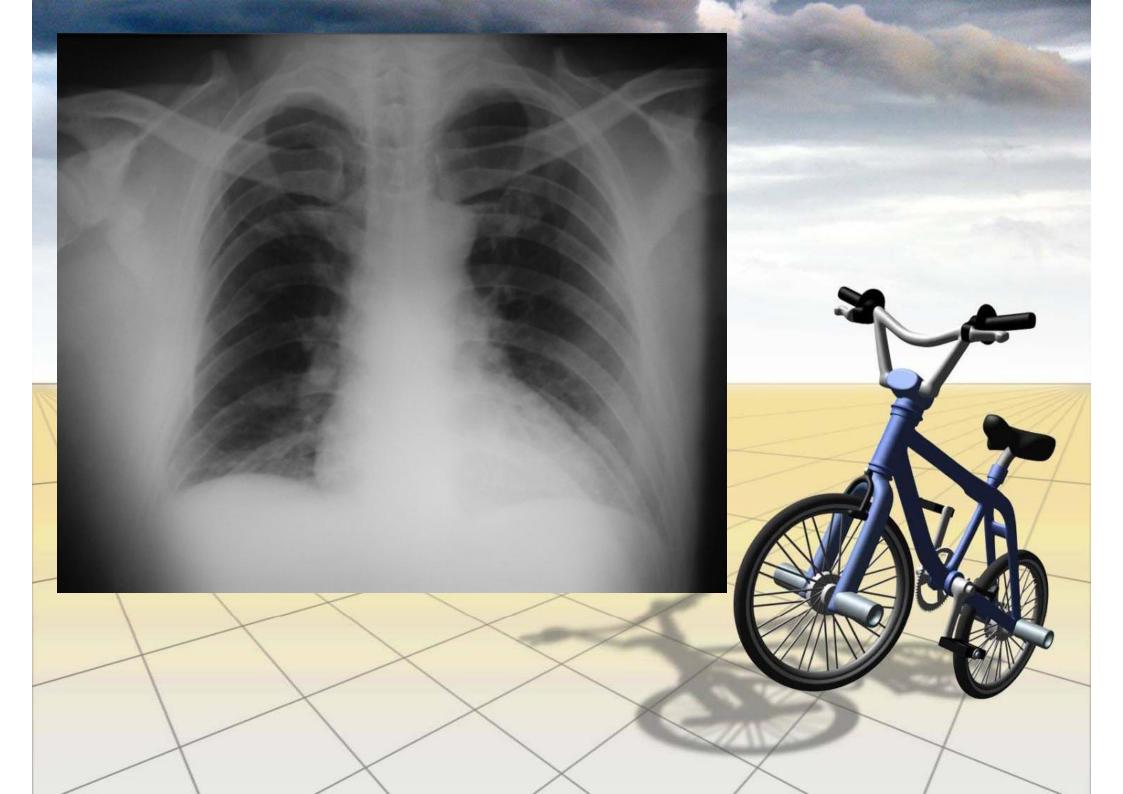

This gentleman fell from the bicycle and sustained right chest contusion during cycling down-slope

A CXR is taken



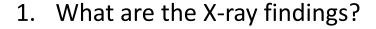

- 2. What are the emergency treatment?
- 3. What are the associated injuries?
- 4. What are the definite management?





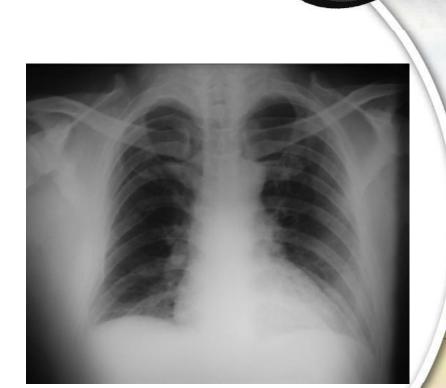

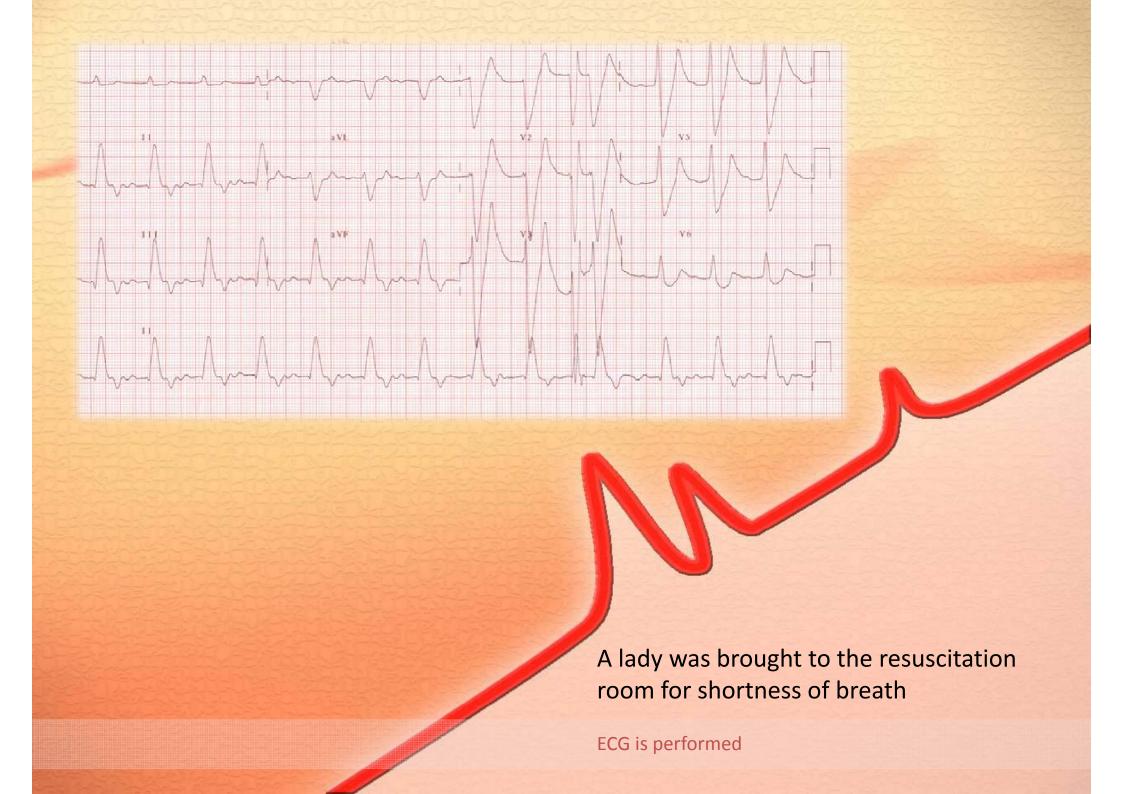

A lady was brought to the resuscitation room for shortness of breath

ECG is performed

- 1. What are the ECG findings?
- 2. What is the diagnosis?
- 3. What are the common causes for QRS widening?
- 4. What are the emergency management?





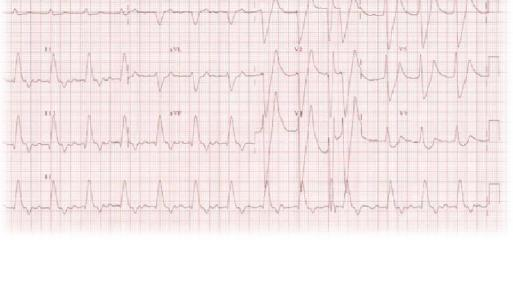

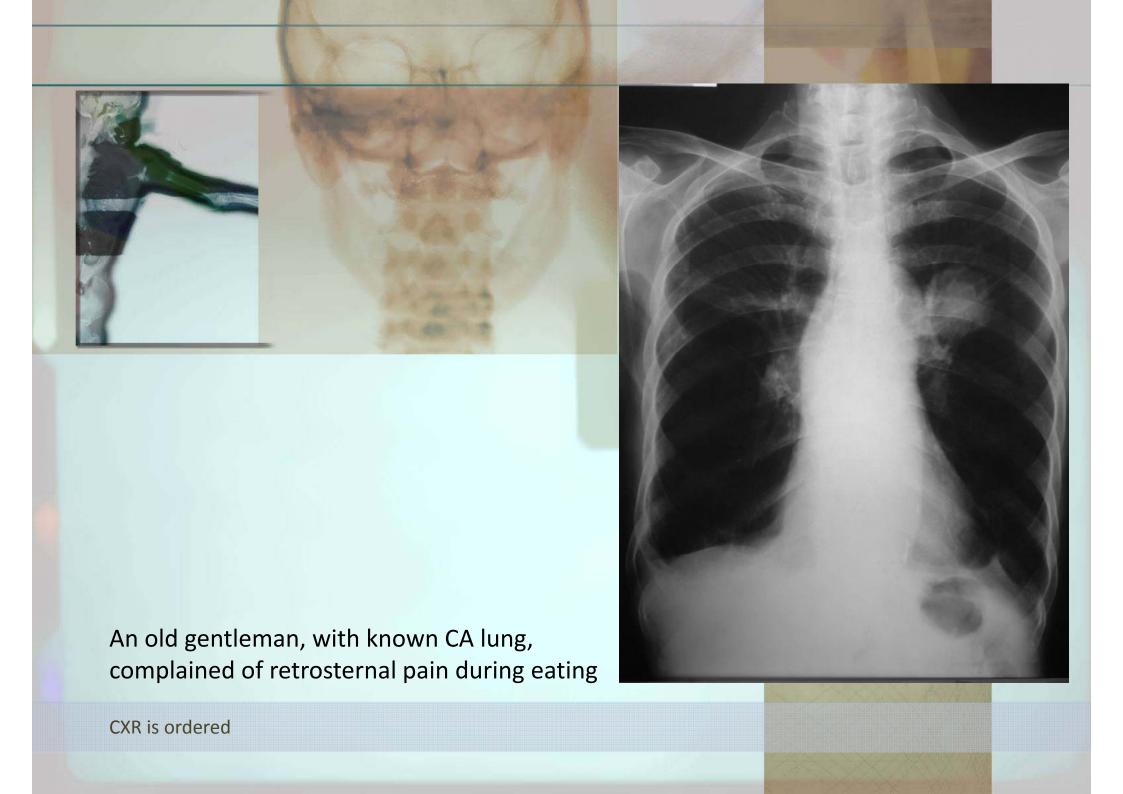

An old gentleman, with known CA lung complained of retrosternal pain during eating

CXR is ordered



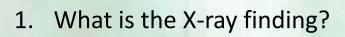

2. What is the diagnosis?



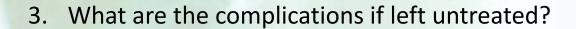

4. What is the management?





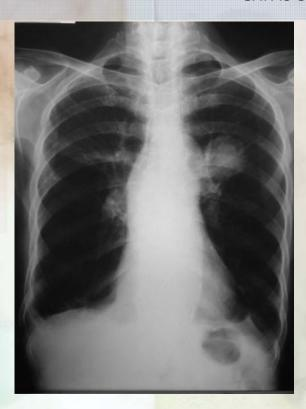

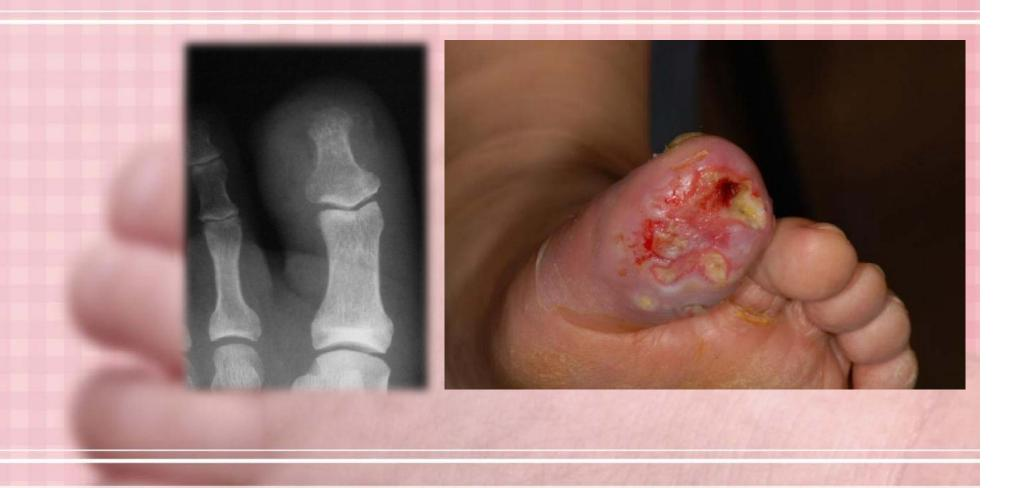

A young gentleman complained of left big toe pain for 2 months

X-ray right big toe is taken

A young gentleman complained of left big toe pain for 2 months

X-ray right big toe is taken

- 1. Describe the clinical findings?
- 2. What are the X-ray finding?
- 3. What is the diagnosis?
- 4. How to manage this condition?



