JCM OSCE (QMH)

7 Sept 2016

14/M present with sudden onset SOB

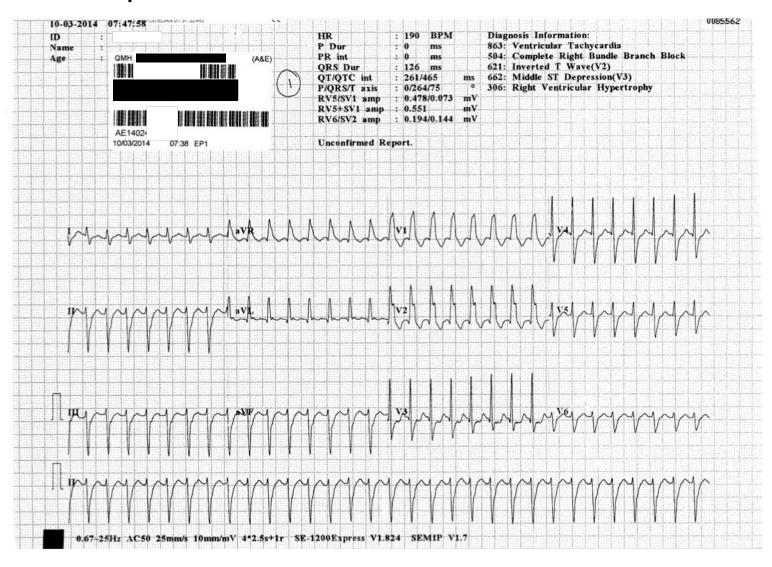

1. What are the ECG Findings:

- 2. What is the diagnosis?
- 3. Differential Diagnosis?
- 4. Management?

- 32/M Construction site worker
- Slipped and fell injury-on-duty, landed on outstretched left hand, complained of left wrist pain and swelling with decreased ROM

Case 2 – X Ray

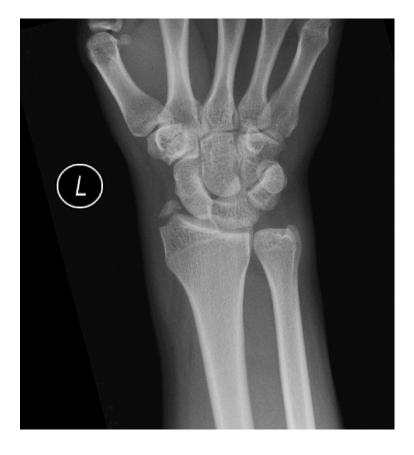

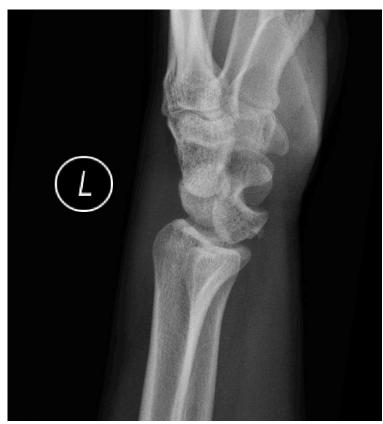

- 1. Describe the X Ray findings
 - *AP*:

■ Lateral:

2. Name the classification system of the injury

3. Name 3 neuro-vascular complications

- 4. Name 1 emergency management if orthopaedic consultation is not immediately available
- 5. Describe 2 approaches to definitive management

- 39/M presented with generalized tonic-clonic seizure for 1 hour
- He appeared to be confused for several hours prior to the seizure
- He has no fever, no TOCC, no recent head injury

Case 3 – plain CT Brain

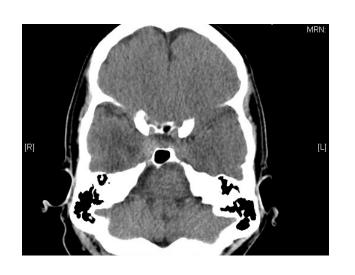

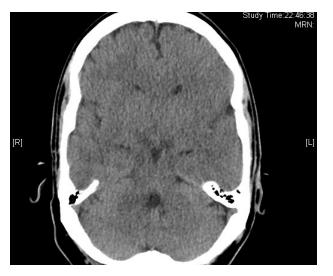

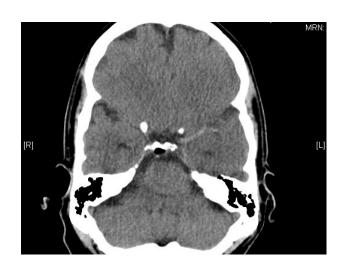

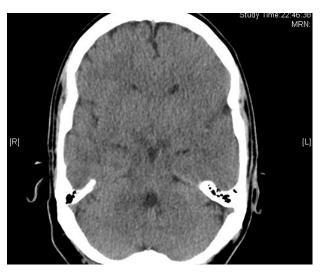

- 1. Name the CT findings
- 2. Diagnosis
- 3. Name 4 early radiological signs for this condition

4. Name 3 imaging options that may aid in management

- 34/M
- presented with sudden onset non-exertional chest pain and right neck pain

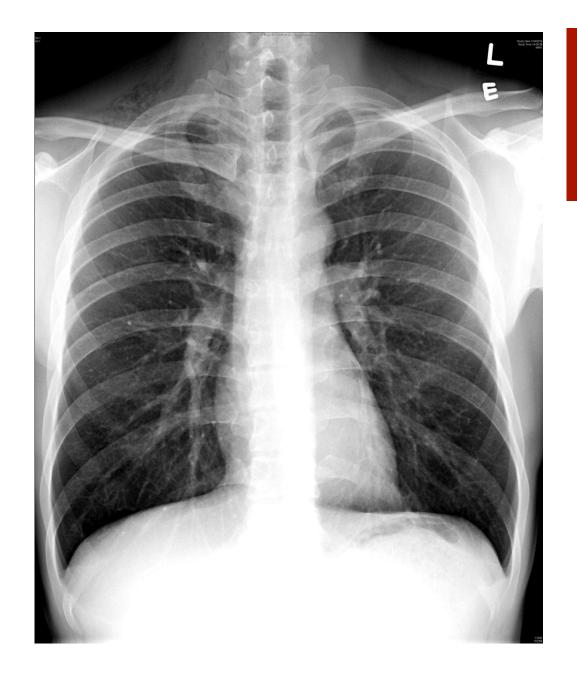

- 1. Name 1 pathological X-Ray finding
- 2. Name 3 possible causes of the above condition

3. Name 1 physical sign of the above condition

4. Name 3 other X-Ray views should be taken

5. Name 1 other imaging that may be useful

- 75/M
 - Suicidal attempt, cut his throat with a knife multiple times
 - Stable, GCS full SpO2 100%
 - Chest clear, AE equal
 - Neurological exam unremarkable

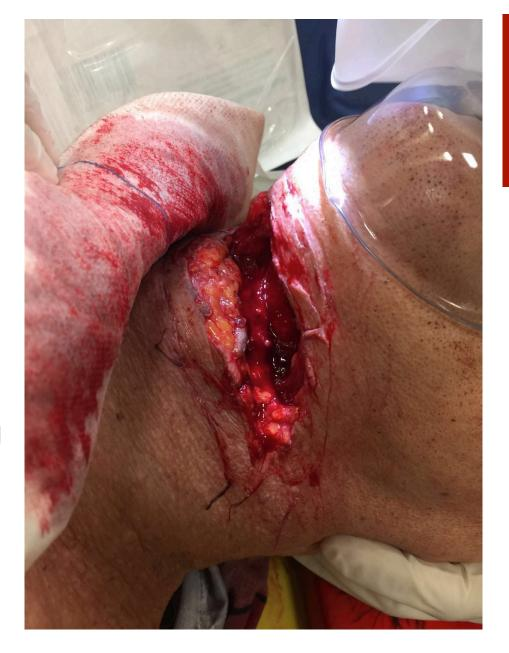

1. How is the neck divided into zones?

- 2. Which zone is injured in the patient
- 3. What structures were possibly injured

4. What immediate measures should be taken in A&E

5. What other investigations may be useful?

6. What complications may need to be looked out for?